



PATIENT

Scout Christo

SPECIES

Canine

BREED

SEX

MN

AGE

WEIGHT

INTERPRETED BY

Remo Lobetti, BVSc,
MMedVet (Med), PhD,
Dipl. ECVIM

IMAGING PERFORMED BY

Seth Mitchel, DVM

HOSPITAL NAME

Treasure Coast Animal
Emergency

REFERRING VET

INVOICE

303200

DATE

8/15/22

PRESENTING CLINICAL SIGNS

History: N/A.

Physical Examination: N/A.

Urinalysis: N/A

CBC: N/A.

Serum Biochemistry: N/A.

Radiographic Findings: N/A.

ULTRASONOGRAPHIC EXAMINATION OF THE ABDOMEN

Urinary System

Full urinary bladder with a normal thickness and appearance of the wall. Normal anechoic urine with no sediment or uroliths evident.

Normal trigone area, proximal urethra (0.7 cm), and iliac blood vessels.

Normal iliac lymph nodes. Ureters not visualized.

Normal renal size (left 6.9 cm, right 7.1 cm), echogenic appearance, cortico-medullary differentiation, pelvis, and capsule.

Reproductive System

Small hypoechogenic prostate (1.2 cm).

Adrenal Glands

Normal shape, echogenic appearance, position, and size. Left 0.67 cm.

Spleen

Normal size and echogenic appearance. Smooth homogenous parenchyma, smooth curvilinear capsule, and normal vasculature. No evidence of inflammatory, neoplastic, infarction, or infiltrative changes noted.

Liver

Normal size, echogenic appearance, portal markings, and curvilinear capsule. No nodules or masses evident. Small gall bladder containing normal anechoic bile. Normal thickness and echogenic appearance of the gall bladder wall. Normal bile duct.



PATIENT

Scout Christo

SPECIES

Canine

BREED

SEX

MN

AGE

WEIGHT

INTERPRETED BY

Remo Lobetti, BVSc,
MMedVet (Med), PhD,
Dipl. ECVIM

IMAGING PERFORMED BY

Seth Mitchel, DVM

HOSPITAL NAME

Treasure Coast Animal
Emergency

REFERRING VET

INVOICE

303200

DATE

8/15/22

Gastrointestinal

Normal appearance of the stomach, duodenum, small intestine, an ileo-cecal junction with no loss of layering, normal wall thickness (duodenum 0.25 cm) and peristaltic activity, and no distension of the lumen. Focal irregular thickening of the colon (1.5 cm) with a mottled echogenic appearance and loss of layering. Hyperechogenic appearance of the mesentery around the mass.

Pancreas

Normal size and echogenic appearance. Normal echogenic appearance of the mesentery and fat surrounding the pancreas.

Free Abdomen

Normal mesenteric lymph nodes (1.1 cm).
No ascites.

ULTRASONOGRAPHIC FINDINGS

Primary findings:

- Colonic mass.

Secondary findings:

- None.

INTERPRETATION OF THE FINDINGS & FURTHER RECOMMENDATIONS

Etiologies for the mass would be neoplasia, granulomatous disease, *Pythium*, abscessation, and focal perforation.

Further assessment would be *Pythium* serology, FNA cytology, and possibly colonoscopy with biopsies.

Specific therapy would be dependent on an etiological diagnosis.



PATIENT

Scout Christo

SPECIES

Canine

BREED

SEX

MN

AGE

WEIGHT

INTERPRETED BY

Remo Lobetti, BVSc,
 MMedVet (Med), PhD,
 Dipl. ECVIM

IMAGING PERFORMED BY

Seth Mitchel, DVM

HOSPITAL NAME

Treasure Coast Animal
 Emergency

REFERRING VET

INVOICE

303200

DATE

8/15/22

IMAGES

Colon



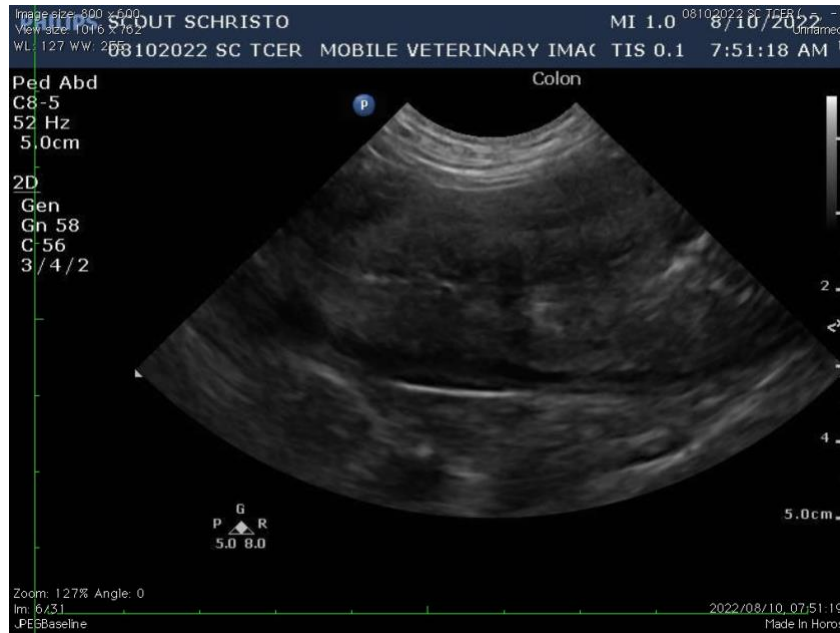

The information and recommendations provided are based on the images presented by the referring veterinarian. No evaluation can be communicated regarding pathology that was not visible in the image/video clips provided.

Thank you for this referral. If the clinical or image interpretation does not parallel your findings or if I can be of any further assistance please contact me.

Remo Lobetti, BVSc, MMedVet (Med), PhD, Dipl. ECVIM (Internal Medicine)
 rlobetti@mweb.co.za